Anatomy Lab Skin and Hair Block Anatomy Model

A-109179





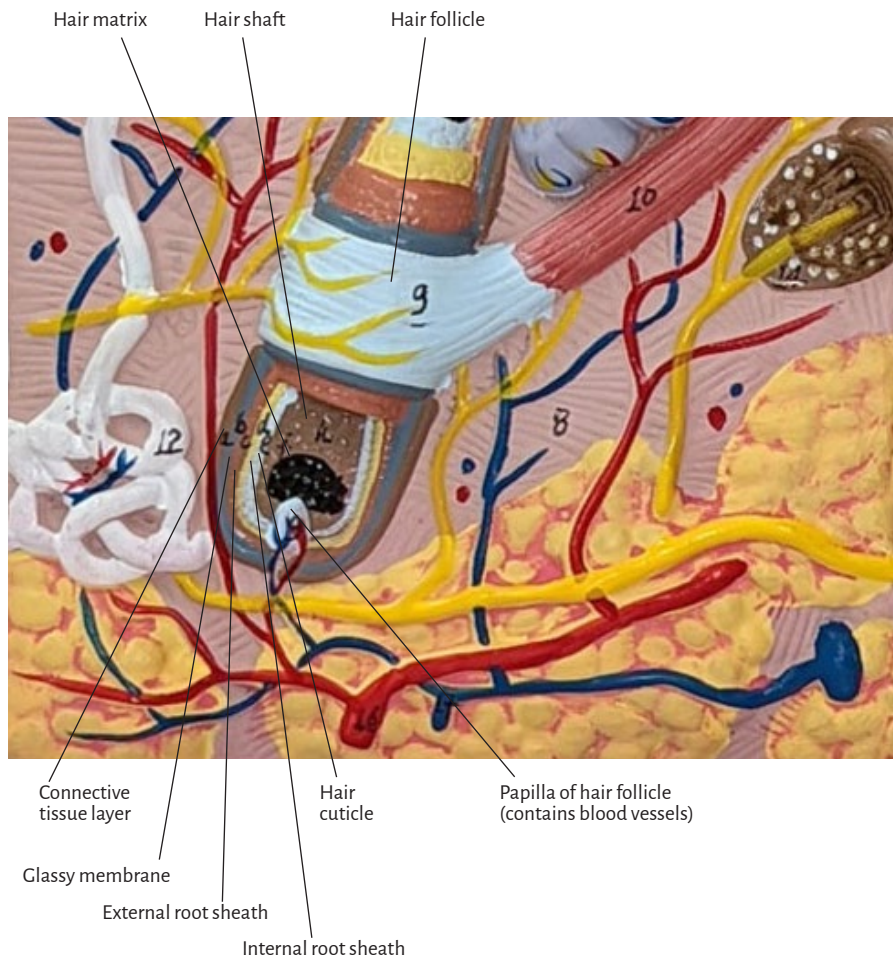

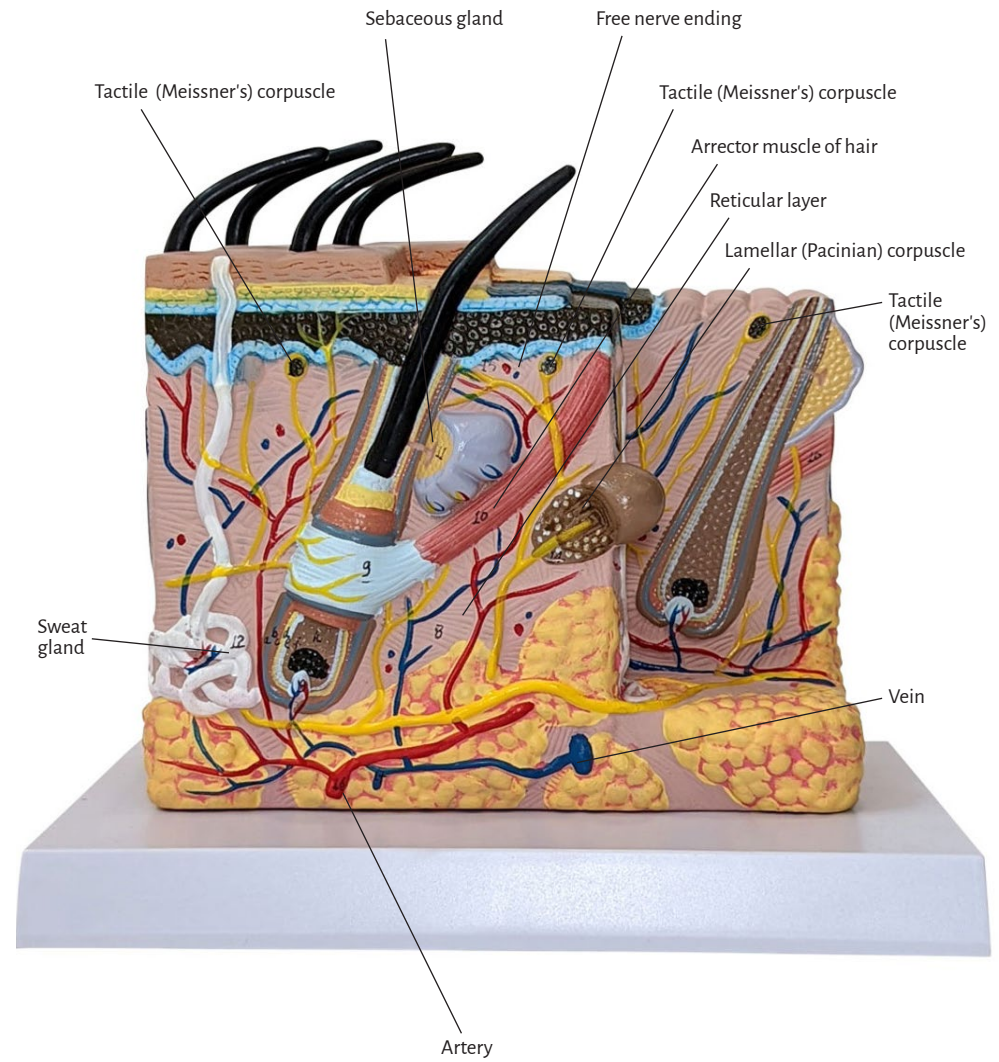

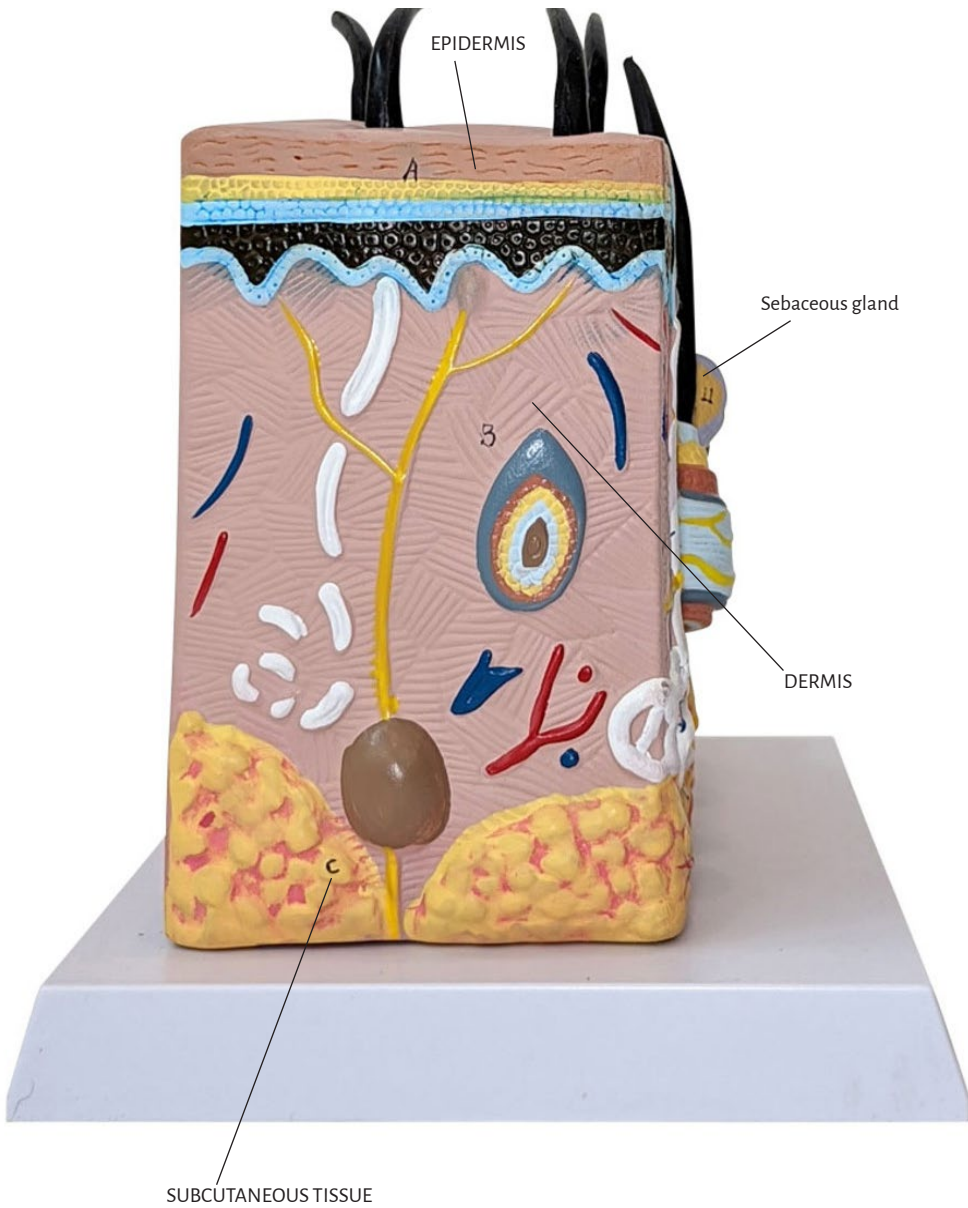

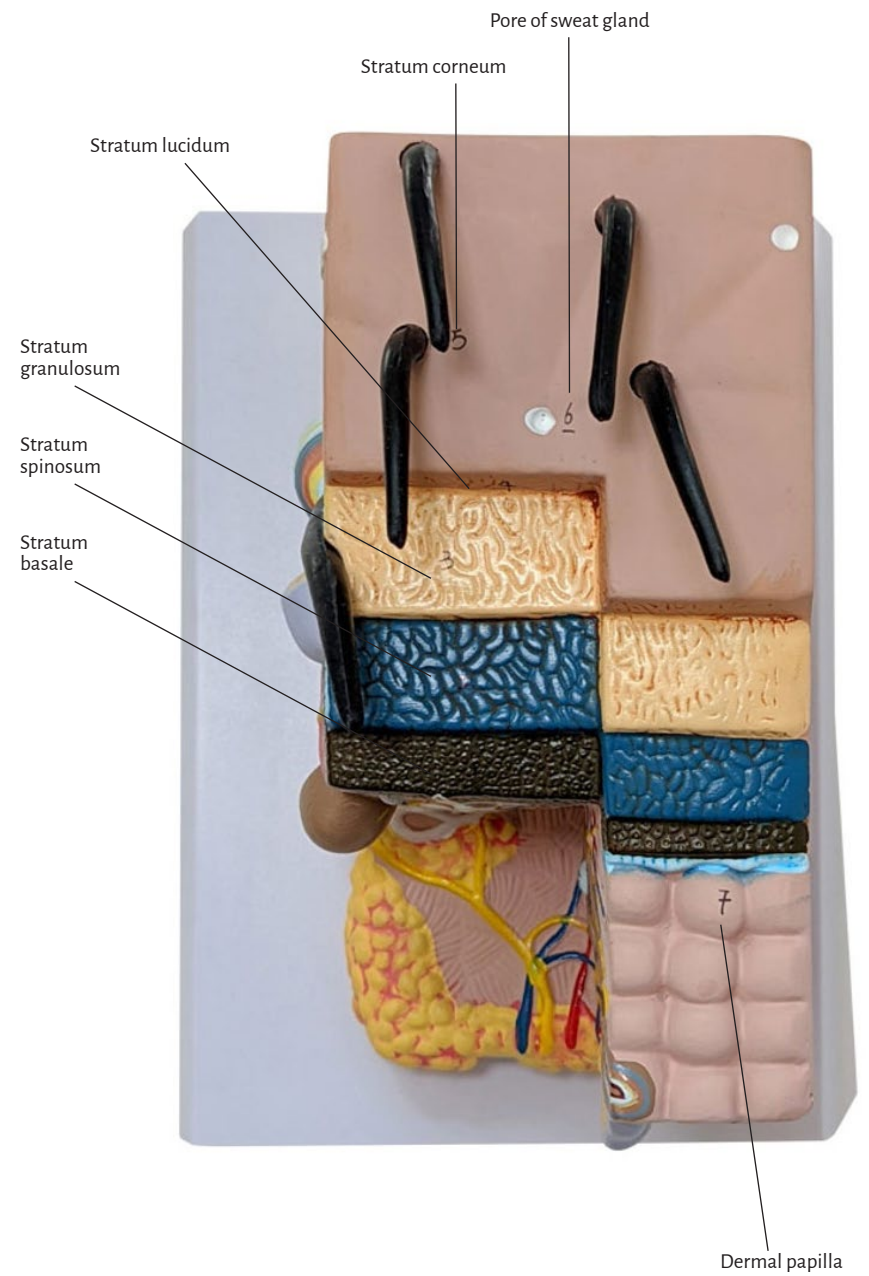

A. EPIDERMIS

- 1.Stratum basale
- 2.Stratum spinosum
- 3.Stratum granulosum
- 4.Stratum lucidum
- 5.Stratum corneum
- 6.Pore of sweat gland

B. DERMIS

- 7.Dermal papilla
- 8.Reticular layer
- 9.Hair follicle
 - a.Connective tissue layer
 - b.Glassy membrane
 - c.External root sheath
 - d.Internal root sheath
 - e.Hair cuticle
 - f.Hair matrix
 - g.Papilla of hair follicle
(contains blood vessels)
 - h.Hair shaft
- 10.Arrector muscle of hair
- 11.Sebaceous gland
- 12.Sweat gland
- 13.Tactile (Meissner's) corpuscle
- 14.Lamellar (Pacinian) corpuscle
- 15.Free nerve ending
- 16.Artery
- 17.Vein

C. SUBCUTANEOUS TISSUE